







The Androgen Excess & Po

Cosmetic options for the Dermatological manifestation of **PCOS**

S Society (International)

The PCOS Society (India) &

The PCOS Society (India) &

The PCOS Society (India) & The Androgen Excess & PCOS Society (International) The Androgen Excess & PCOS Society (International) The Androgen Excess & PCOS Society (International)

The PCOS Society (India) &

The PCOS Society (India) &

The PCOS Society (India) & The Androgen Excess & PCOS Society (International) The Androgen Excess & PCOS Society (International) The Androgen Excess & PCOS Society (International)



The PCOS Society (India) &















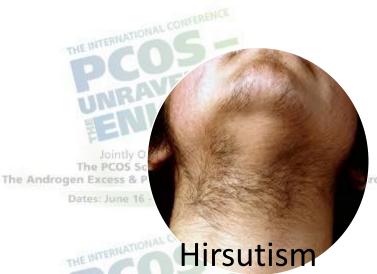

The PCOS Society (India) & The Androgen Excess & PCOS Society (International) The Androgen Excess

Dates: June 16 - 18, 2017 Bengaluru

The PCOS Society (India) & rogen Excess & PCOS Society (International) The Androgen Excess & PCOS

PCOS

THE INTERNATA

The PCC

The PCOS Socie

Acne

ciety (India) &

The PCOS Society (India) & COS Society (International) The Androgen Excess & PCOS Society (International)

PCOS Society (India) &

June 16 - 18, 2017 Bengaluru

cess & PCOS Society (International)

Dates: June 16 - 18, 2017 Bengaluru

The Androgen Excess & PCOS Acanthosis

Dates: June 16 - 18, 201 nigricans

iternational)

aluru

hair loss

The PCOS Society (India) & The PCOS Society (International) The Androgen Excess & PCOS Society (International)

Dates: June 16 - 18, 2017

Dermatological manifestations in PCOS¹

- Acne Resistant or recurrent (95%)
 - Hirsuitism(60%)
 - Seborrhea(47.5%)
 - Acanthosis nigricans(20%)
- Female Pattern hair loss(12.5%)

Hirsutism and AN are reliable markers for biochemical hyperandrogenism ²



- 1. J Eur Acad Dermatol Venereol 2015 Jan;29(1):42-7. Cutaneous manifestations of the subtypes of polycystic ovary syndrome in Korean patients. Hong JS, Kwon HH, Park SY Jung JY et al.
- 2. JAMA Dermatol 2016 Apr;152(4):391-8. Cutaneous Findings and Systemic Associations in Women With Polycystic Ovary Syndrome.Schmidt TH, Khanijow K Cedars MI

Hirsuitism in PCOS – Why to treat

The Androgen Excess & PCOS Society (International) The An

Clinician vs Self-ratings of Hirsutism in Patients With Polycystic Ovarian Syndrome

Associations With Quality of Life and Depression

MANA Dormatol 2016-152/7)-792 799

JAMA Dermatol. 2016;152(7):783-788.

• Ferriman Galaway score – Patient and Physician

Dates: June 16 - 18, 2017 Bengaluru

The PCOS Society (India) & The Androgen Excess & PCOS Society (Internationa

Skindex QOL assessment

Beck Depression inventory Fast Screen

THE INTERNATIONAL COMPENSATION OF THE INTERNATION OF THE INTERNATI

• FG score Mean Patient 13.3/ Physcian Mean 8.63

Dates: June 16 - 18, 2017 Bennaluru

etes: June 16 - 18, 2017 Bennaluru

Dates: June 16 - 18, 2017 Bengaluru









Hirsuitism in PCOS – How to treat

- Traditional depilation Waxing, Plucking, Threading,
 - Depilatory creams Cause inadvertent damage to epidermis Post inflammatory hyperpigmentation
- Psedofolliculitis and Follicular prominence appearance

The

 Laser Hair Reduction: Targets melanin in the hair root – results are predictable, long growth delay between treatments, improvement of overlying skin

The PCOS Society (India) & The PCOS Society (India) & The PCOS Society (India) & The Androgen Excess & PCOS Society (International) The Androgen Excess & PCOS Society (International)

Dates: June 16 - 18, 2017 Bengaluru

The PCOS Society (India) & Androgen Excess & PCOS Society (International)

Dates: June 16 - 18, 2017 Bengaluru









Hirsuitism in PCOS – Challenges with LHR

- In women with PCOS, laser treatment is associated with a poorer than expected reduction in hair counts and Hair Free Interval following treatment. However, offering more than six treatments does have additional benefits in terms of prolonging HFI and overall patient satisfaction with treatment is very high. 3
 - LHR Reduces severity and anxiety in this subgroup. 4

- 3. J Plast Reconstr Aesthet Surg 2007;60(4):426-31. Laser hair removal in women with polycystic ovary syndrome. McGill DJ, Hutchison C McKenzie E McSherry E Mackay IR
- 4. Br J Dermatol. 2005 May;152(5):986-92.A randomized controlled trial of laser treatment among hirsute women with polycystic ovary syndrome. Clayto WJ, Lipton M, Elford J

Hirsuitism in PCOS – Challenges

The Androgen Excess & PCOS Society (International) The Androgen Excess & PCOS Society (International)

More number of session to achieve clinical results (8.1 Treatment

sessions vs 5). ⁵

The PCOS Society (India) &

The PCOS Society (India) & The Androgen Excess & PCOS Society (International) The Androgen Excess & PCOS Society (International) The Androgen Excess & PCOS Society (International)

The PCOS Society (India) &

The PCOS Society (India) &

5. J Nepal Health Res Counc 2014 Jan; 12(26):59-62.

Hormonal profile and efficacy of long pulse Nd-YAG laser in treatment of hirsutism.

Karn D, K C S, Timalsina M, Gyawali P

The Androg







iternational)

Improving the outcome of LHR in PCOS

- Hirsuitism increases with weight gain ⁶
 - Increased insulin sensitivity by metformin enhances IPL assisted hair removal in patients with polycystic ovary syndrome.
 - Finasteride helps reduce FG score 8
- 6. Endocr Pract. 2015 Nov;21(11):1291-300.AMERICAN ASSOCIATION OF CLINICAL ENDOCRINOLOGISTS, AMERICAN COLLEGE OF ENDOCRINOLOGY, AND ANDROGEN EXCESS AND PCOS SOCIETY DISEASE STATE CLINICAL REVIEW: GUIDE TO THE BEST PRACTICES IN THE EVALUATION AND TREATMENT OF POLYCYSTIC OVARY SYNDROME--PART 1.Goodman NF, Cobin RH Futterweit W, Glueck JS
- 7. Dermatology. 2009;218(3):231-6. Increased insulin sensitivity by metformin enhances intense-pulsed-light-assisted hair removal in patients with polycystic ovary syndrome. Rezvanian H, Adibi N, Siavash M Miner 8. va Ginecol 1997 Oct;49(10):463-8. Finasteride and flutamide in the treatment of hirsutism. Falsetti L, De Fusco D, Rosina B

THE INTERNATIONAL CONFERENCE THE INTERNATIONAL CONFERENCE THE INTERNATIONAL CONFERENCE After 4 sessions Before laser hair reduction (India) & Society (International) The Androgen 2017 Bengaluru zed by (India) & Society (International) The Androgen 2017 Bengaluru The Androgen Excess & PCOS Society (International) The Androgen Excess & PCOS Society (International) The Androgen Excess & PCOS Society (International) iternational) Dates: June 16 - 18, 2017 Bengaluru Dates: June 16 - 18, 2017 Bengaluru Dates: June 16 - 18, 2017 Bengaluru aluru

THE INTERNATIONAL CONFERENCE Before laser hair reduction





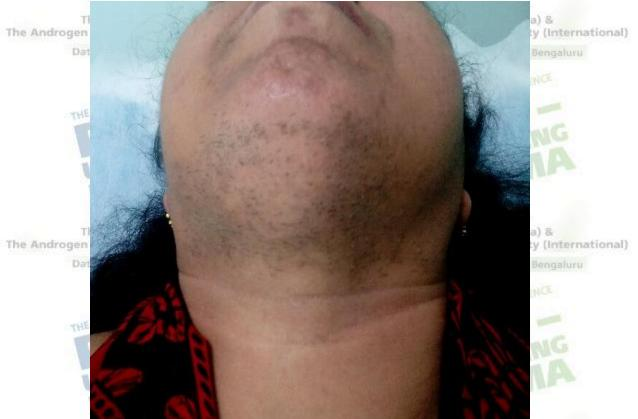

e PCOS Society (India) & Excess & PCOS Society (International)

es: June 16 - 18, 2017 Bengaluru

Jointly Organized by e PCOS Society (India) & Excess & PCOS Society (International)

es: June 16 - 18, 2017 Bengaluru

The PCOS Society (India) & The Androgen Excess & PCOS Society (International) The Androgen Excess & PCOS Society (International) The Androgen Excess & PCOS Society (International)

Dates: June 16 - 18, 2017 Bengaluru





iternational)

aluru



The PCOS Society (India) &

Dates: June 16 - 18, 2017 Bengaluru



The PCOS Society (India) &

Dates: June 16 - 18, 2017 Bengaluru





Before

Jointly Organized by The PCOS Society (India) & :OS Society (Internation

Jointly Organized by The PCOS Society (India) &



The PCOS Society (India) & il) The Androgen Excess & PCOS Society (International)

Dates: June 16 - 18, 2017 Bengaluru



Jointly Organized by The PCOS Society (India) & il) The Androgen Excess & PCOS Society (International)

Dates: June 16 - 18, 2017 Bengaluru









iternational)

aluru

The PCOS Society (India) & The Androgen Excess & PCC Dates: June 16 - 1

THE INTERNATIONA

The PCOS Soci The Androgen Excess & PCC

Dates: June 16 -

The PCOS Soci The Androgen Excess & PCC

Dates: June 16:

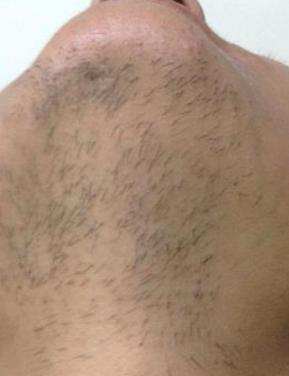

©Dr Dixit Cosmetic Dermatology

18, 2017 Bengaluru

iety (India) & OS Society (Internation

18, 2017 Bengaluru

iety (India) & OS Society (Internation

18, 2017 Bengaluru

© Dr. Dixit Cosmetic Dermatology







Acne in PCOS

• Can be resistant, recurrent

- Look for PCOS in adults with acne
- Look for PCOS in patients resistant to Isotretinoin

Metformin in adoloscents and young adults

Spironolactone and OCPs in older patients

Isotretinoin in cumulative doses

The Androgen Excess & PCOS Society (International) The Androgen Excess & PCOS Society (International) The Androgen Excess & PCOS Society (International)











The Androger

Adult acne on isotretinoin and OCP

UNRAVELING ENIGMA



June 16 - 18, 2017 Bengaluru



PCOS Society (India) & xcess & PCOS Society (International

: June 16 - 18, 2017 Bengaluru



PCOS Society (India) & ccess & PCOS Society (International

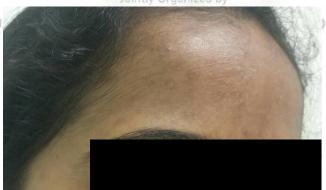



Dates: June 16 - 18, 2017 Bengaluru











aluru











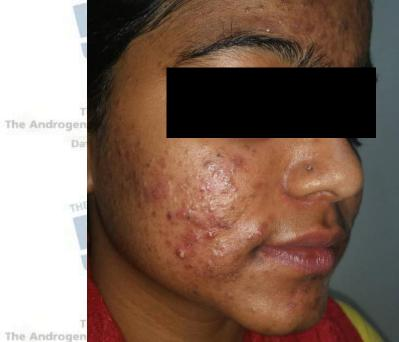





June 16 - 18, 2017 Bengaluru

The PCOS Society (India) & The Androgen Excess & PCOS Society (International) Dates: June 16 - 18, 2017 Bengaluru

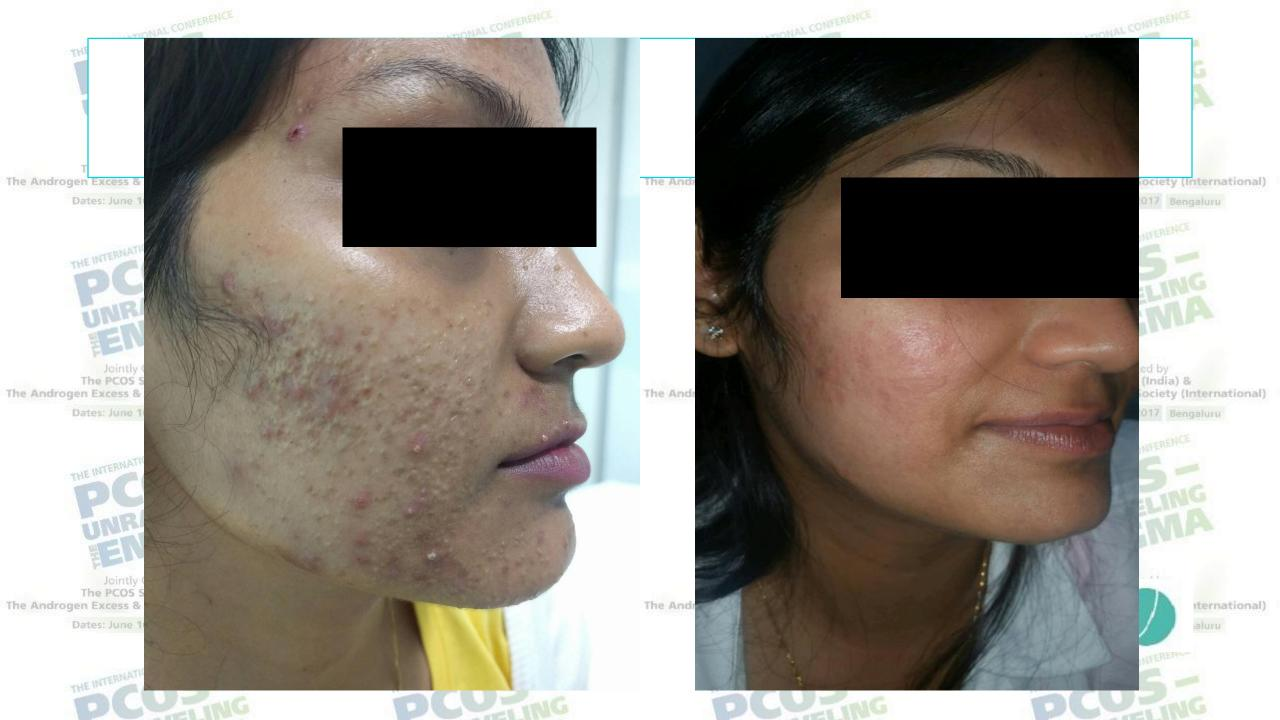

Should you evaluate all patients with acne for androgen excess?⁹

- Amsterdam ESHRE/ASRM-sponsored third PCOS Consensus Workshop Group suggested that acne is not commonly associated with hyperandrogenemia
- 207 women, aged between 18 and 45 years, suffering mainly from
 - eacher at a university Excess & PCOS Society (India) & The Androgen Ex
- 72% of acneic women had clinical and/or biochemical hyperandrogenemia, with the most common cause being PCOS
 - 9 Eur J Obstet Gynecol Reprod Biol 2017 Jan 23;211:21-25. Is acne a sign of androgen excess disorder or not? Uysal G, Sahin Y, Unluhizarci K

What cosmetic treatments can we offer?

The Androgen Excess & PCOS Society (International) The Androgen Excess & PCOS Society (International) The Androgen Excess & PCOS Society (International) The Androgen Excess & PCOS Society (International)

- Chemical peels Salicylic, Glycolic, Retinol, Black peels and TCA
 - Exfoliation, reduction in acne, comedones
 - Reduction in post inflammatory hyperpigmentation
 - Reduction in scarring
- Faster recovery and decreases need for higher doses of medication
 - Biolight- LED
 - Reduced the sebum secretion by targeting porphyrins in the P acnes
 - Reduces the inflammation by biomodulation

Jointly Organized by
The PCOS Society (India) & The PCOS Society (India) & The PCOS Society (India) & Excess & PCOS Society (International) The Androgen Excess & PCOS Society (International)

Dates: June 16 - 18, 2017 Bengaluru

The PCOS Society (India) & ternational) The Androgen Excess & PCOS Society (International)

Dates: June 16 - 18, 2017 Bengaluru









Cosmetic treatment for acne

The Androgen Excess & PCOS Society (International) The Androgen Excess & PCOS Society (International) Laser photofacials Microneedle RF treatments

The PCOS Society (India) &

The PCOS Society (India) &

The PCOS Society (India) & The Androgen Excess & PCOS Society (International) The Androgen Excess & PCOS Society (International) The Androgen Excess & PCOS Society (International)



The PCOS Society (India) &

Target the seborrhea and decrease the pigmentation

Help to reduce acne scars

The PCOS Society (India) &

The PCOS Society (India) & The Androgen Excess & PCOS Society (International) The Androgen Excess & PCOS Society (International) The Androgen Excess & PCOS Society (International)

The PCOS Society (India) &















Acanthosis nigricans

The Androgen Excess & PCOS Society (International) The Androgen Excess & PCOS Society (International) The Androgen Excess & PCOS Society (International) The Androgen Excess & PCOS Society (International)

- Weight loss
- Alpha lipoic acid, myoinositol evidence?
- Metformin
- TCA peels¹⁰

Jointly Organized by
The PCOS Society (India) &
drogen Excess & PCOS Society (Internation

Jointly Organized by
The PCOS Society (India) &
The Androgen Excess & PCOS Society (Internatio

The PCOS Society (India) &
The Androgen Excess & PCOS Society (International

• Fractional CO2 laser, long pulsed Alexandrite laser¹¹

10.J Dermatolog Treat. 2014 Jun;25(3):223-5. Using trichloroacetic acid in the treatment of acanthosis nigricans: a pilot study. Zayed A, Sobhi RM Abdel Halim DM

11. Caspian J Intern Med. 2016 Fall;7(4):290-293. Comparison of long-pulsed alexandrite laser and topical tretinoin-ammonium lactate in axillary acanthosis nigricans: A case series of patients in a before-after trial. Ehsani A, Noormohammadpour P, Goodarzi A

MONAL CONFERENCE

The Androgen Excess & PCOS Society (International) T

Dates: June 16 - 18, 2017 Bengaluru

The PCOS Society (India) & The Androgen Excess & PCOS Society (International)

Dates: June 16 - 18, 2017 Bengaluru

The PCOS Society (India) & The Androgen Excess & PCOS Society (International)

Dates: June 16 - 18, 2017 Bengaluru



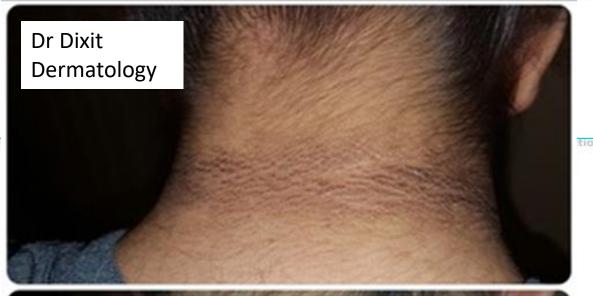

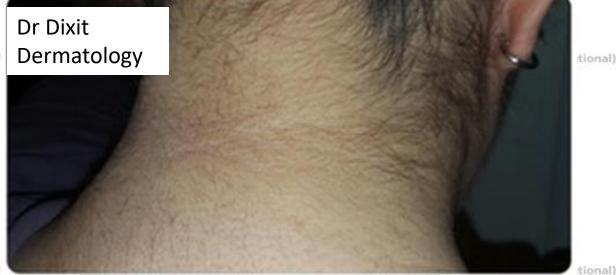







Dates: June 16 - 18, 2017 Bengaluru



Dates: June 16 - 18, 2017 Bengaluru



The PCOS Society (India) & tional) The Androgen Excess & PCOS Society (International)

Dates: June 16 - 18, 2017 Bengaluru









iternational)

aluru

Female pattern hair loss

- 5 % Minoxidil vs 3[%] 12
- Oral Finasteride vs topical finasteride
- Spironolactone
- Biotin, Zinc, Caffiene
 - Low level laser therapy
 - PRP¹³

12.J Biol Regul Homeost Agents. 2016 Oct-Dec;30(4):1153-1155.Minoxidil dose response study in female pattern hair loss patients determined to be non-responders to 5% topical minoxidil. McCoy J¹, Goren A², Kovacevic M², Shapiro J

13. Double-Blind, Placebo-Controlled Pilot Study on the Use of Platelet-Rich Plasma in Women With Female Androgenetic Alopecia. Puig CJ, Reese R, Peters M. Dermatol Surg. 2016 Nov; 42(11):1243-1247



THE INTERNATIONAL CONFERENCE THE INTERNATIONAL CONFERENCE Female pattern hair loss



(International)

(International)

engaluru

engaluru

Dates: June 16: THE INTERNATION

The Androgen Excess & Pr

The PCOS So

The PCOS So The Androgen Excess & Pr

Dates: June 16:



The Androgen Excess & PCOS Society (International) Dates: June 16 - 18, 2017 Bengaluru

Dates: June 16 - 18, 2017 Bengaluru

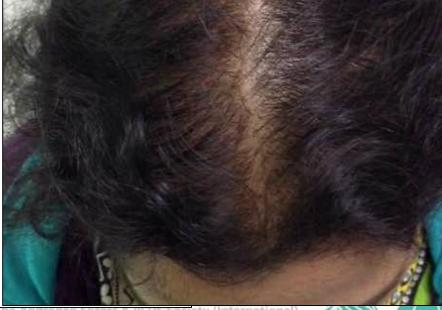

Dates: June 16 - 18, 2017 Bengaluru







THE INTERNATIONAL CONFERENCE







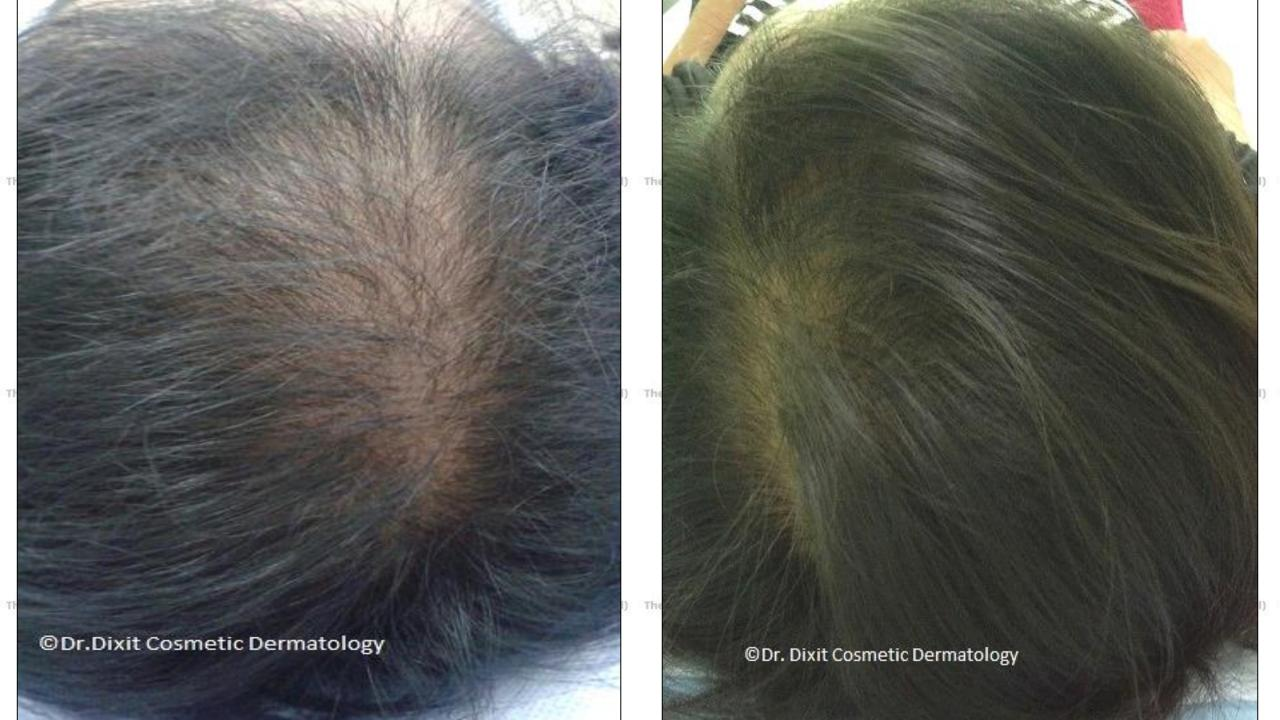



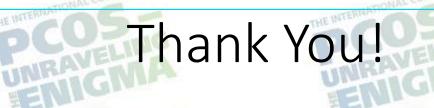

Jointly Org The PCOS Soci en Excess & PCI

rtes: June 15 - 1

PCC UNRAL EENI

Jointly Org The PCOS Soci en Excess & PCO

Dates: June 15 -

Dr. Dixit

Cosmetic Dermatology-

ia) & ty (International)

engaluru

NG

y ia) & ity (International)

HCE

dr.rasya@gmail.com

Jointly Org. drdixitdermatology@gmail.com

www.dermatologistinbangalore.com

iternational)

aluru







